Diagnostic Pathology



Open Access Case Report

Clinical-histopathological correlation in a case of Coats' disease

Bruno F Fernandes*1,2, Alexandre N Odashiro1,2, Shawn Maloney1, Moyses E Zajdenweber¹, Andressa G Lopes³ and Miguel N Burnier Jr^{1,2}

Address: ¹Department of Ophthalmology and Pathology. The McGill University Health Center & Henry C. Witelson Ocular Pathology Laboratory. Montreal, Canada, ²Department of Ophthalmology. Federal University of Sao Paulo - UNIFESP/EPM. São Paulo, Brazil and ³Department of Ophthalmology. Hospital dos Servidores dos Estado. Rio de Janeiro, Brazil

Email: Bruno F Fernandes* - bruno.mtl@gmail.com; Alexandre N Odashiro - alexandrenakao@yahoo.com.br; Shawn Maloney - scm005@hotmail.com; Moyses E Zajdenweber - moysesz@uol.com.br; Andressa G Lopes - andressagl@uol.com.br; Miguel N Burnier - miguel.burnier@mcgill.ca

* Corresponding author

Published: 30 August 2006

Received: 15 August 2006 Accepted: 30 August 2006 Diagnostic Pathology 2006, 1:24 doi:10.1186/1746-1596-1-24

This article is available from: http://www.diagnosticpathology.org/content/1/1/24

© 2006 Fernandes et al; licensee BioMed Central Ltd.

This is an Open Access article distributed under the terms of the Creative Commons Attribution License (http://creativecommons.org/licenses/by/2.0), which permits unrestricted use, distribution, and reproduction in any medium, provided the original work is properly cited.

Abstract

Background: Coats' disease is a non-hereditary ocular disease, with no systemic manifestation, first described by Coats in 1908. It occurs more commonly in children and has a clear male predominance. Most patients present clinically with unilateral decreased vision, strabismus or leukocoria. The most important differential diagnosis is unilateral retinoblastoma, which occurs in the same age group and has some overlapping clinical manifestations.

Case presentation: A 4 year-old girl presented with a blind and painful right eye. Ocular examination revealed neovascular glaucoma, cataract and posterior synechiae. Although viewing of the fundus was impossible, computed tomography disclosed total exsudative retinal detachment in the affected eye. The eye was enucleated and subsequent histopathological evaluation confirmed the diagnosis of Coats' disease.

Conclusion: General pathologists usually do not have the opportunity to receive and study specimens from patients with Coats' disease. Coats' disease is one of the most important differential diagnoses of retinoblastoma. Therefore, It is crucial for the pathologist to be familiar with the histopathological features of the former, and distinguish it from the latter.

Background

Coats' disease is a non-hereditary ocular disease, with no systemic manifestation, first described by Coats in 1908[1]. It occurs more commonly in children and has a clear male predominance (69%) [2]. Most patients present clinically with unilateral decreased vision, strabismus or leukocoria [3]. The most important differential diagnosis is unilateral retinoblastoma, which occurs in the same age group and has some overlapping clinical manifestations [4].

Although there are several articles discussing the clinical variations and treatment modalities for Coats' disease, histopathological reports are not seen that often since currently there are conservative ways to treat the disease. Consequently, an enucleation specimen that permits a histopathological study with reference to the basis of the disease is rare.

In this study, we report a case of Coats' disease in a young girl, and evaluate the histopathological abnormalities underlying clinical findings.

Case report

A 4 year-old girl presented with a red and painful right eye. Visual acuity was no light perception in the right eye and 20/20 in the left. Slit lamp examination of the right eye revealed mild corneal edema, neovascular glaucoma, cataract and posterior synechiae (Fig. 1). Fundoscopy was impossible because of media opacity. Intraocular pressure was 35 mmHg in the right eye and 14 mmHg in the left one. Ocular examination of the left eye was unremarkable. Computerized Tomography showed total retinal detachment and heterogeneous subretinal fluid (Fig. 2). The eye was enucleated and a porous polyethylene orbital sphere was implanted.

Histopathological evaluation disclosed total exudative retinal detachment and disorganization of the anterior segment (Fig. 3). The subretinal fluid was composed of PAS-positive material, cholesterol clefts and lipid-laden macrophages (Fig. 4). Lipid deposition was also seen in the retina inducing granulomatous inflammation foreign-body type (Fig. 5). In addition to the other findings, the presence of telangiectasic retinal vessels (Fig. 6) confirmed the diagnosis of Coats' disease.

Immunohistochemical studies were also performed. Vimentin was positive in all layers of the detached retina while Fibronectin expression was limited to the in the

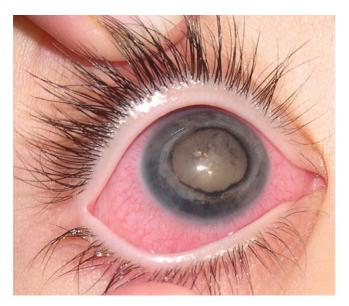

Figure I
Clinical photography. Conjunctival hyperemia, mild corneal edema, posterior synechiae and cataract.

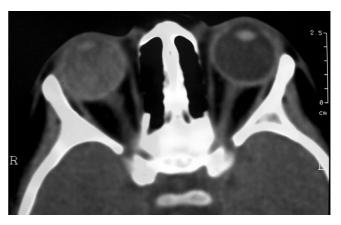

Figure 2
Computed Tomography. Total exsudative retinal detachment in the right eye.

internal limiting membrane. The lipid-laden macropages in the subretinal fluid and within the retina were positive for CD-68. The telangiectasic vessels of the retina lacked the expression of Factor VIII.

Conclusion

The exsudative retinal detachment in Coats' disease is caused by leakage of lipoproteic fluid from telangiectasic retinal vessels. These fusiform or saccular venous dilations tend to involve the temporal parafoveal quadrant of the retina and are especially common superotemporally. The

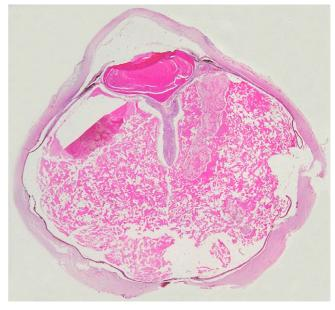

Figure 3
Coats' disease: histopathological findings. Total exsudative retinal detachment (H&E).

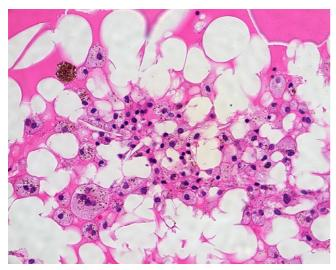

Figure 4Coats' disease: histopathological findings. Subretinal fluid with cholesterol clefts and lipid-laden macrophages (H&E. Original magnification × 400).

presence of those vessel abnormalities differentiates Coats' disease from other causes of retinal detachment [2]. Immunohistochemical characteristics of the disease include the positive reaction for vimentin, fibronectin and CD68[5], which were verified by the results from the present study. A decrease in the number of endothelial cells in the telangiectasic retinal vessels was evident using Factor VII immunostaining. This finding supports previous studies using electron microscopy [6].

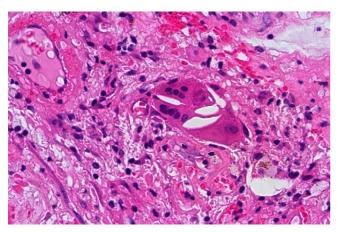

Figure 5Coats' disease: histopathological findings. Intraretinal cholesterol deposition triggering a giant cell reaction foreign-body type (H&E. Original magnification × 400).

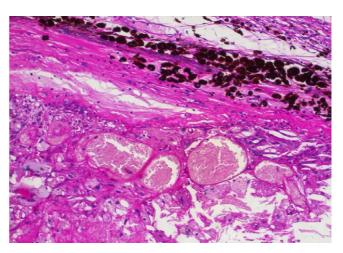

Figure 6
Coats' disease: histopathological findings. Telangiectasic retinal vessels (PAS. Original magnification × 200).

Clinically, the list of differential diagnosis of Coat's disease includes retinoblastoma, persistent hyperplastic primary vitreous (PHPV) and toxocariasis. Those diseases can be distinguished based on histopathological findings. Retinoblastoma is the most common primary intraocular malignancy of childhood [7]. Histologically, it is characterized by the presence of cells with round nuclei arranged in cuffs that surrounds retinal vessels [8]. Fleurettes, Flexner-Wintersteiner and Homer-Wright rosettes can be present depending on the degree of differentiation of the tumor [9]. PHPV, first described in 1955, consists of a congenital malformation of the primary vitreous that is characterized by a retrolental white plaque of fibrovascular tissue, visible through the pupil [10]. In cases with anterior PHPV, the ciliary processes are drawn inward by their attachment to the fibrotic tissue, often lying against the posterior lens, while, in cases with posterior PHPV, strands of glial tissue extend from the retina into the vitreous [11]. Toxocariasis is an infection by the nematode larvae of Toxocara canis. One of the manifestations of the ocular infection is a formation of a retrolental mass that constitutes the chronically inflamed and contracted vitreous, and an abcess or granuloma where the larva can be found [12].

General pathologists usually do not have the opportunity to receive and study specimens from patients with Coats' disease. Even ophthalmic pathologists rarely receive an enucleated eye because of Coats' disease. Ophthalmologists usually diagnose the disease in its earlier stages, enabling them to save the globe and even useful vision in most of the cases [13].

The diagnosis of Coats' disease and the exclusion of unilateral retinoblastoma in this particular case was made on

clinical grounds and confirmed by histopathological evaluation. Although there are more conservative treatments to Coats' disease, enucleation is still indicated in cases with extensive exudative retinal detachment and secondary neovascular glaucoma [14]. The patient herein described presented as stage 4 of Coat's disease where treatments modalities other than enucleation were not effective.

Coats' disease is the second most common cause of pseudoretinoblastoma [15], being responsible for approximately 7% of the enucleations where the clinical diagnosis was retinoblastoma [16]. Thus, It is crucial for the pathologist to be familiar with the histopathological features of Coats' disease in order to differentiate it from retinoblastoma. The prognosis differs considerably from one disease to the other. Coats' disease has no associations with any systemic abnormalities. The patient is considered cured once the ocular manifestations are controlled and systemic treatment is unnecessary [4]. A misdiagnosis of retinoblastoma can submit a child to the potential risks and side effects of chemotherapy. On the other hand, retinoblastoma is a malignancy with a high mortality rate when not properly diagnosed and treated [17].

In summary, our report aims to document and illustrate the histopathological features of Coats' disease in a four year-old girl and to highlight the importance of establishing the correct differential diagnosis.

Competing interests

The author(s) declare that they have no competing interests.

Authors' contributions

BFF was responsible for the acquistion of clinical data and writing of the manuscript. ANO did the histopathological evaluation and drafting of the manuscript. SM assisted in the histopathological evaluation and revision of the manuscript. MZ participated in the design of the study and performed the critical revision of the manuscript. AGL assisted in the aquistion of clinical data and helped to draft the manuscript. MNBJr. participated in its design and coordination and helped to revise the manuscript. All authors read and approved the final manuscript.

References

- Coats G: Forms of retinal diseases with massive exsudation. R Lond Ophthalmol Hosp Rep 1908:440-525.
- Chang MM, McLean IW, Merritt JC: Coats' disease: a study of 62 histologically confirmed cases. J Pediatr Ophthalmol Strabismus 1984, 21:163-168.
- Shields JA, Shields CL, Honavar SG, Demirci H: Clinical variations and complications of Coats disease in 150 cases: the 2000 Sanford Gifford Memorial Lecture. Am J Ophthalmol 2001, 131:561-571.

- Shields JA, Shields CL: Review: coats disease: the 2001 LuEsther T. Mertz lecture. Retina 2002, 22:80-91.
- Weller M, Bresgen M, Heimann K, Wiedemann P: [Immunohistology of proliferative vitreoretinopathy following giant tear detachment]. Klin Monatsbl Augenheilkd 1989, 195:323-325.
- Tripathi R, Ashton N: Electron microscopical study of Coat's disease. Br | Ophthalmol 1971, 55:289-301.
- Melamud A, Palekar R, Singh A: Retinoblastoma. Am Fam Physician 2006, 73:1039-1044.
- Burnier MN, McLean IW, Zimmerman LE, Rosenberg SH: Retinoblastoma. The relationship of proliferating cells to blood vessels. Invest Ophthalmol Vis Sci 1990, 31:2037-2040.
- Schouten-van Meeteren AY, van der Valk P, van der Linden HC, Moll AC, Imhof SM, Huismans DR, Loonen AH, Veerman AJ: Histopathologic features of retinoblastoma and its relation with in vitro drug resistance measured by means of the MTT assay. Cancer 2001, 92:2933-2940.
- Reese AB: Persistent hyperplastic primary vitreous. Am J Ophthalmol 1955, 40:317-331.
- Haddad R, Font RL, Reeser F: Persistent hyperplastic primary vitreous. A clinicopathologic study of 62 cases and review of the literature. Surv Ophthalmol 1978, 23:123-134.
- Green WR: Inflammatory Diseases and Conditions. In Ophthalmic Pathology: An Atlas and Textbook Volume 2. 4th edition. Edited by: Spencer WH. Philadelphia, W.B. Saunders; 1996:833-840.
- Ridley ME, Shields JA, Brown GC, Tasman W: Coats' disease. Evaluation of management. Ophthalmology 1982, 89:1381-1387.
- Silodor SW, Augsburger JJ, Shields JA, Tasman W: Natural history and management of advanced Coats' disease. Ophthalmic Surg 1988, 19:89-93.
- Shields JA, Parsons HM, Shields CL, Shah P: Lesions simulating retinoblastoma. J Pediatr Ophthalmol Strabismus 1991, 28:338-340.
- Chuah CT, Lim MC, Seah LL, Ling Y, Chee SP: Pseudoretinoblastoma in enucleated eyes of Asian patients. Singapore Med J 2006, 47:617-620.
- Chang CY, Chiou TJ, Hwang B, Bai LY, Hsu WM, Hsieh YL: Retinoblastoma in Taiwan: survival rate and prognostic factors. Jpn J Ophthalmol 2006, 50:242-249.

Publish with **Bio Med Central** and every scientist can read your work free of charge

"BioMed Central will be the most significant development for disseminating the results of biomedical research in our lifetime."

Sir Paul Nurse, Cancer Research UK

Your research papers will be:

- available free of charge to the entire biomedical community
- peer reviewed and published immediately upon acceptance
- cited in PubMed and archived on PubMed Central
- yours you keep the copyright

Submit your manuscript here: http://www.biomedcentral.com/info/publishing_adv.asp

